La cage thoracique (le sternum, les cartilages et les cotes)

شكل رقم (6) يوضح القفص الصدري

(Michel
Joubard, Marie-
Françoise
Bouilland et all,
2009, p 30)

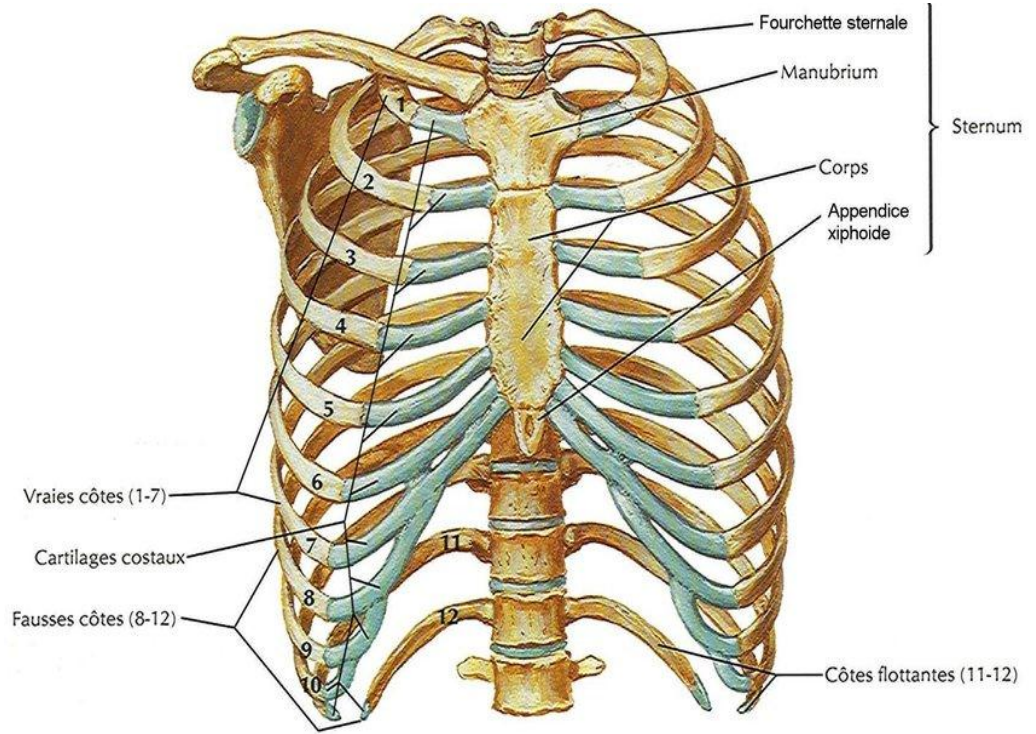

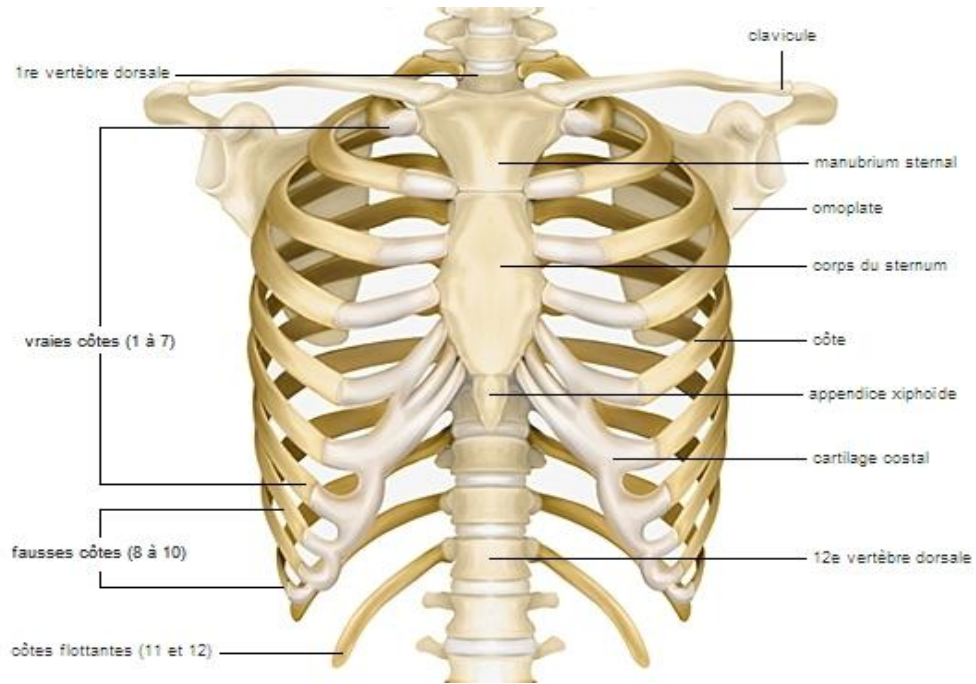

4 الحزام المنكبي: la ceinture scapulaire



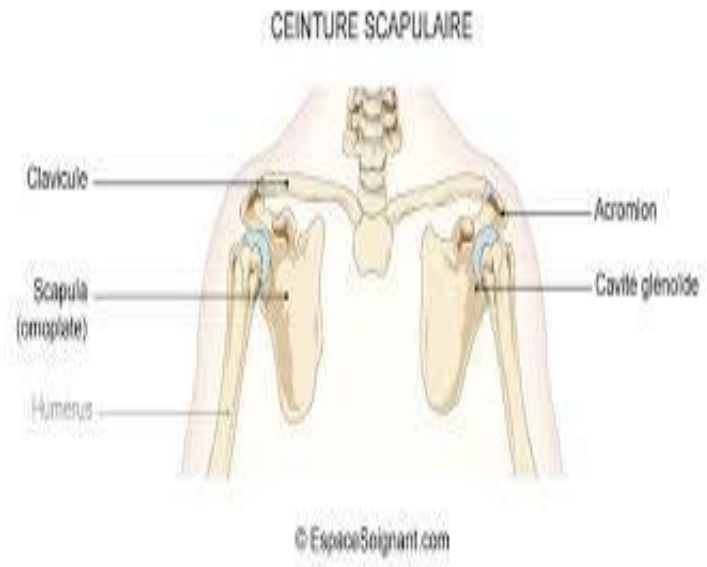

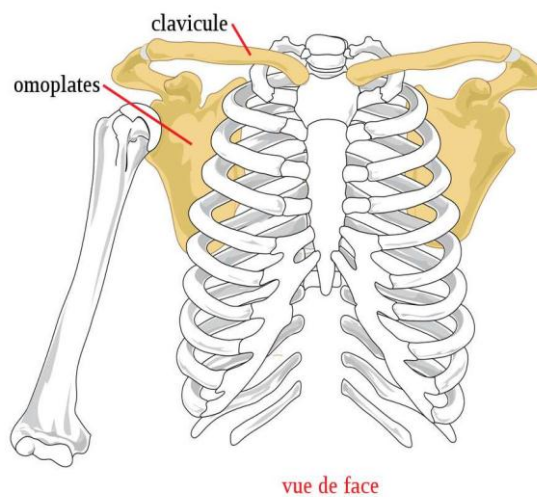

الحزام الحوضي: la ceinture pelvienne -



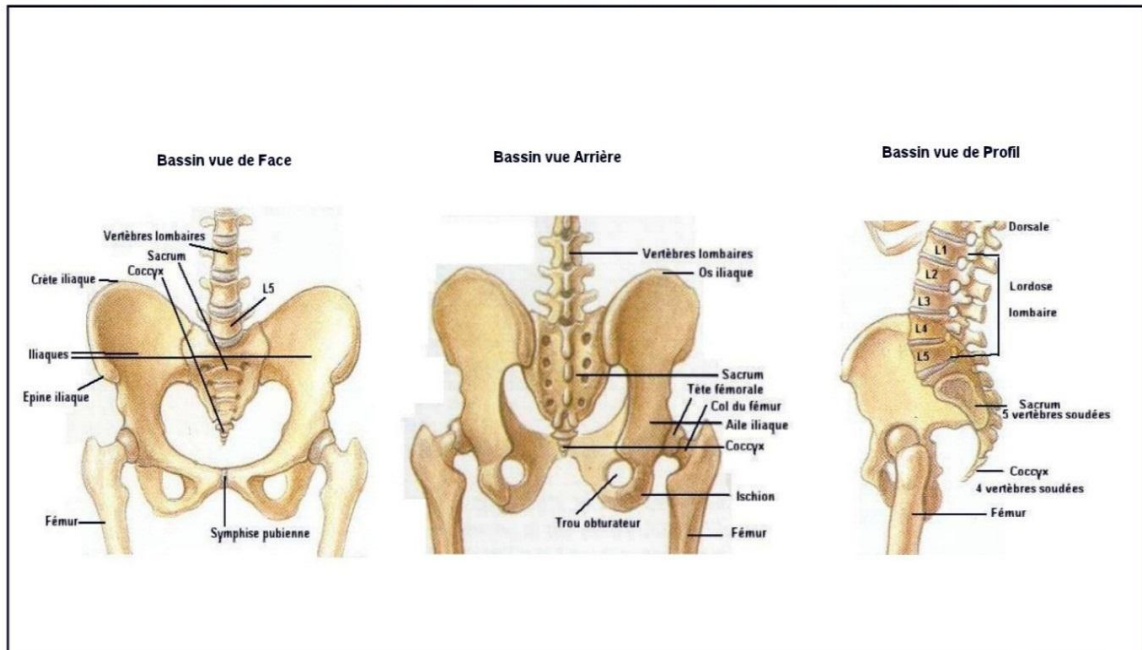

Micha
Anatomie du Bassin
basos0.jpg